EL DIENTE

Corte de un molar



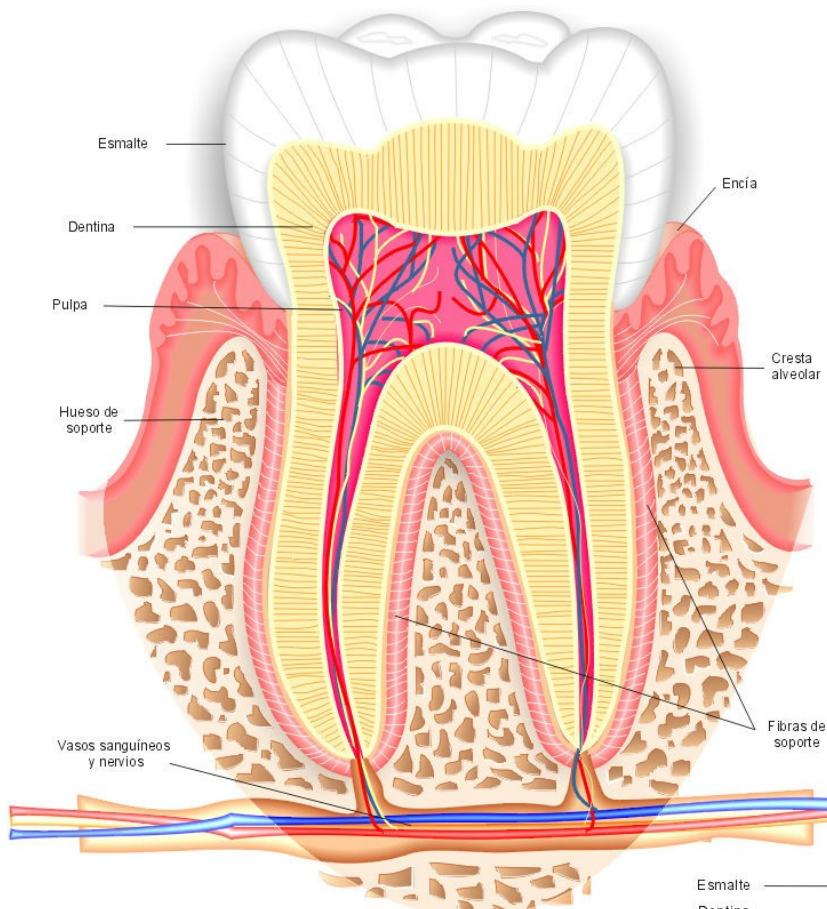

Vista externa de un molar



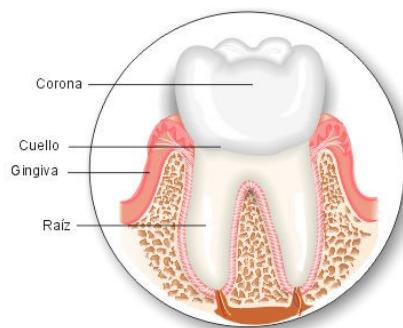

Unión gíngivo-dentaria



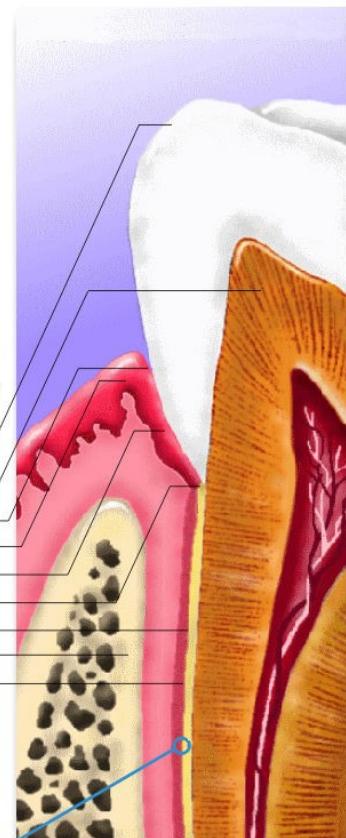

Arcadas dentarias en dentición permanente



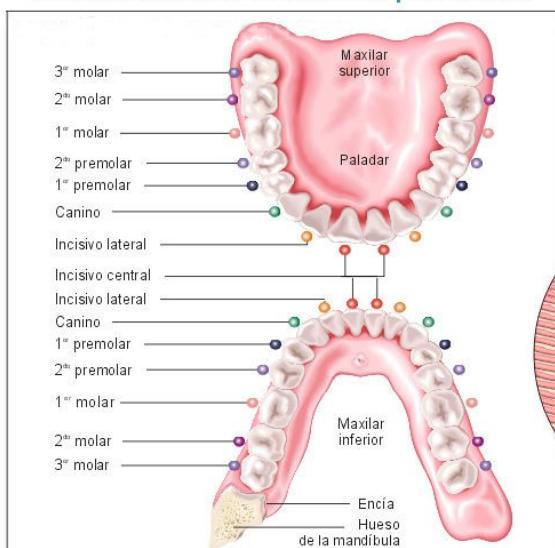

Ligamento periodontal

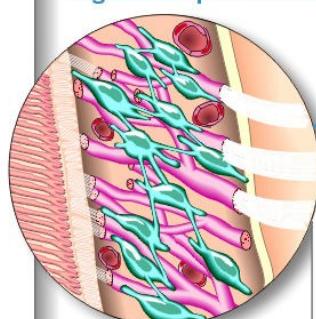

Unión gíngivo-dentaria (vista frontal)

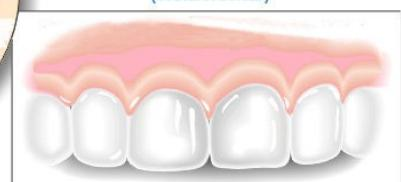

LOS ÓRGANOS DE LOS SENTIDOS

La piel y el sentido del tacto



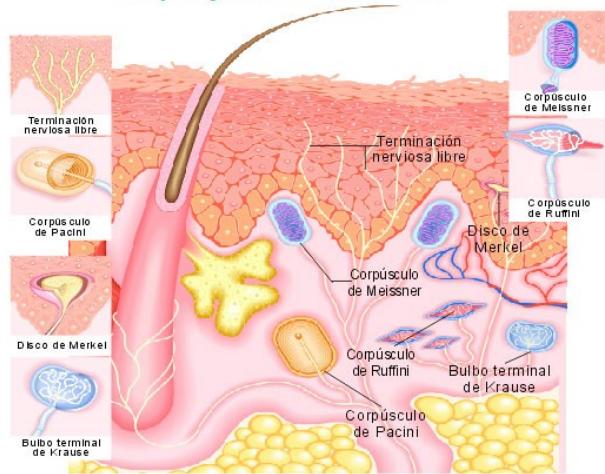

La lengua y el sentido del gusto



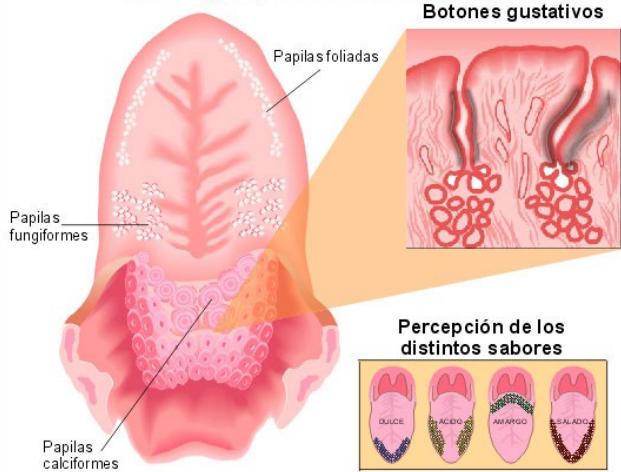

El oído y el sentido de la audición



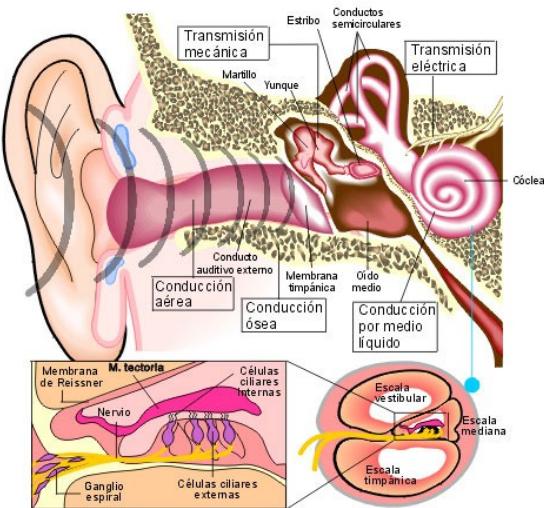

Las fosas nasales y el sentido del olfato



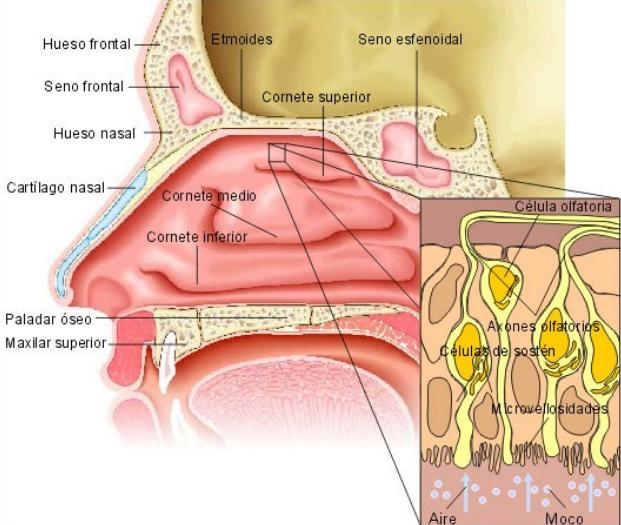

El ojo y el sentido de la visión

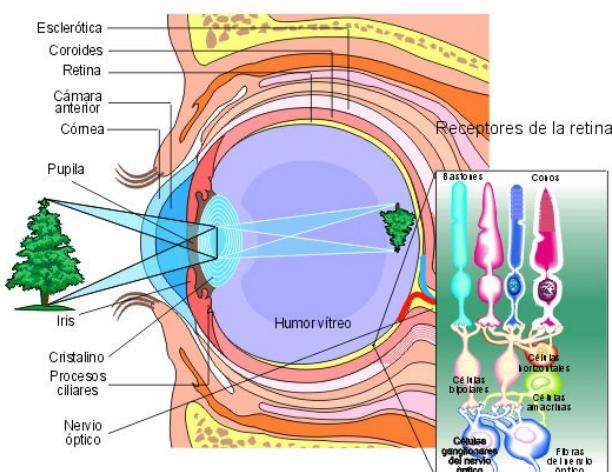

Áreas sensitivas corticales

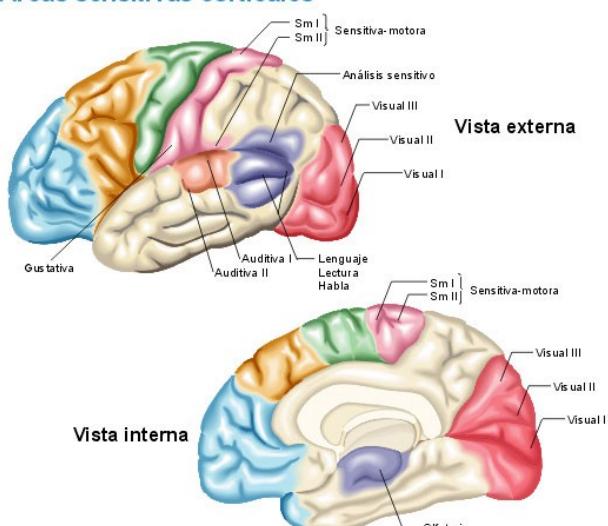

EL SISTEMA OSTEOMUSCULAR

Cuerpo humano, músculos y huesos



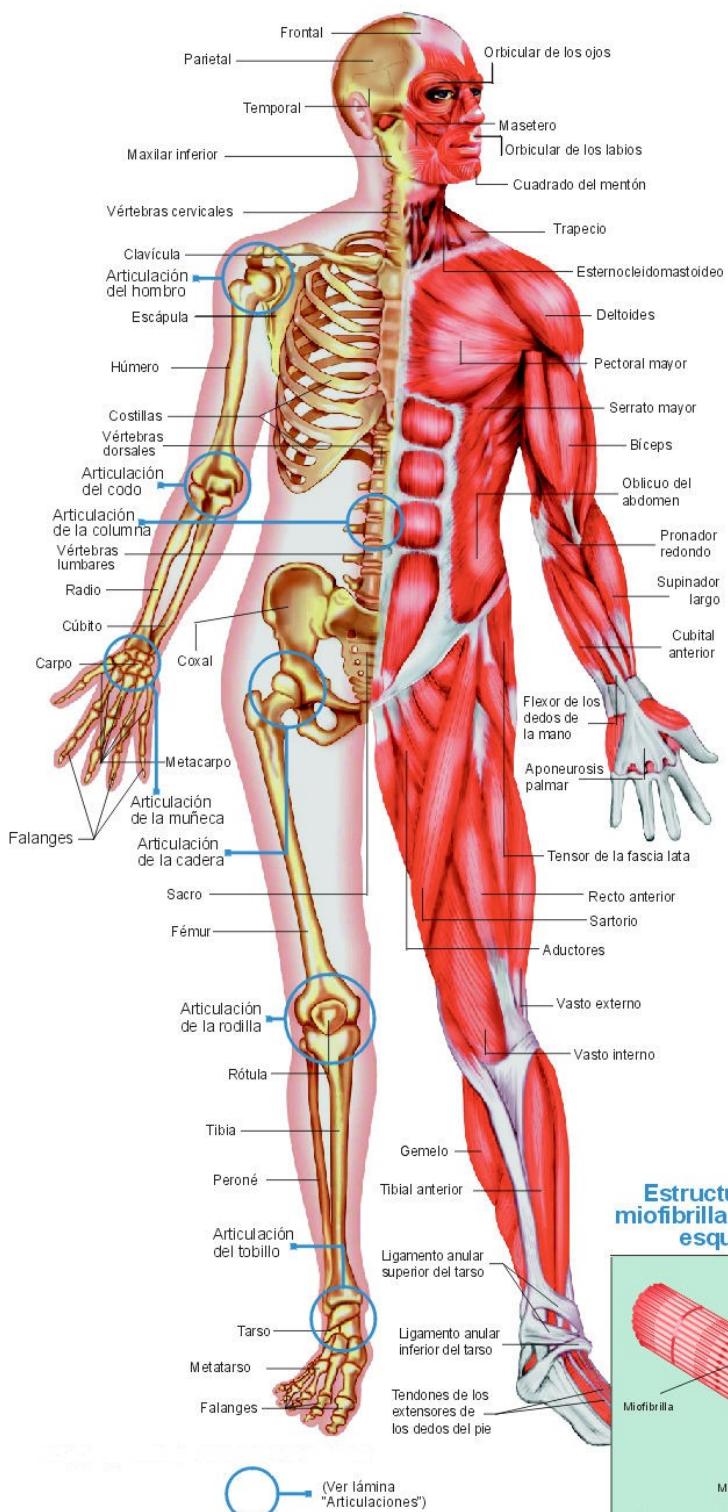

Estructura del hueso largo



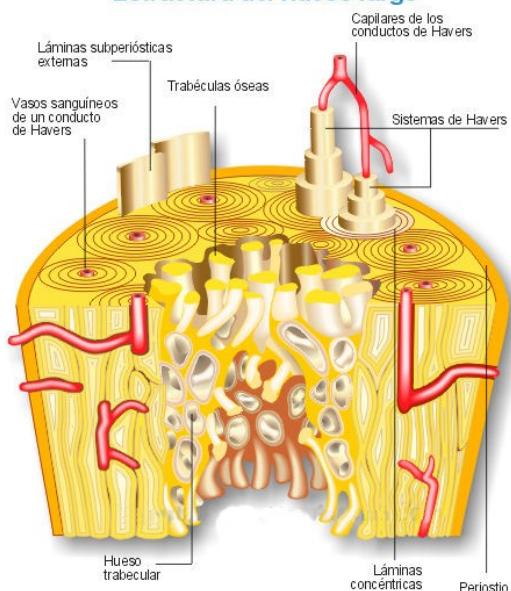

Anatomía de un músculo esquelético

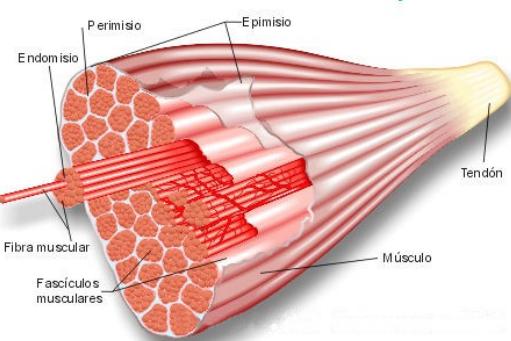

Estructura de una fibra muscular

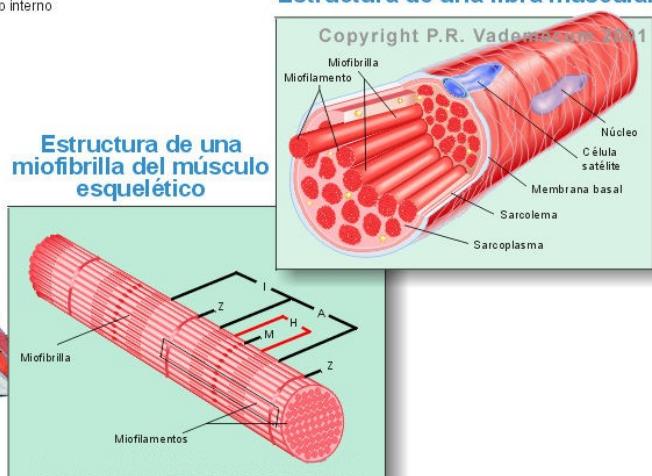

SISTEMA ENDOCRINO

Glándula hipófisis



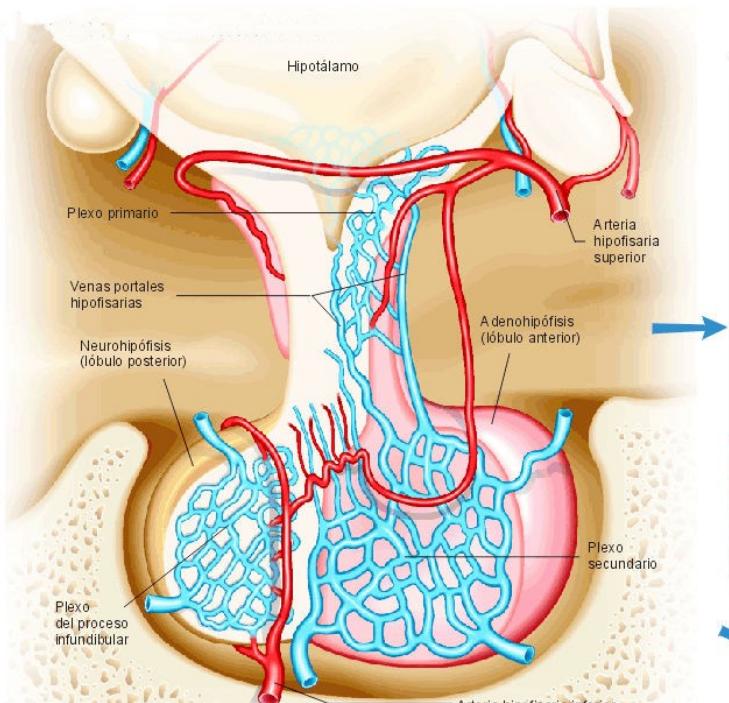

Glándula suprarrenal



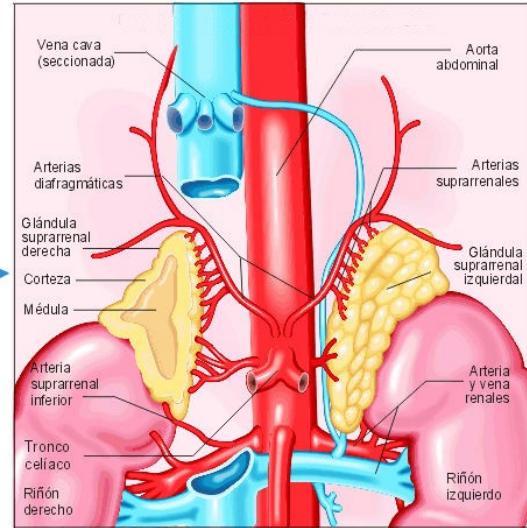

Glándulas tiroides y paratiroides



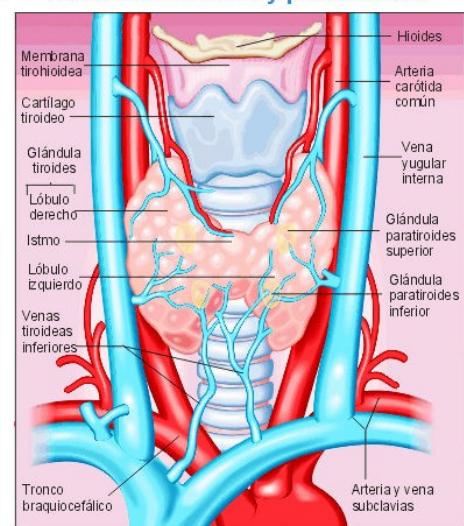

Páncreas



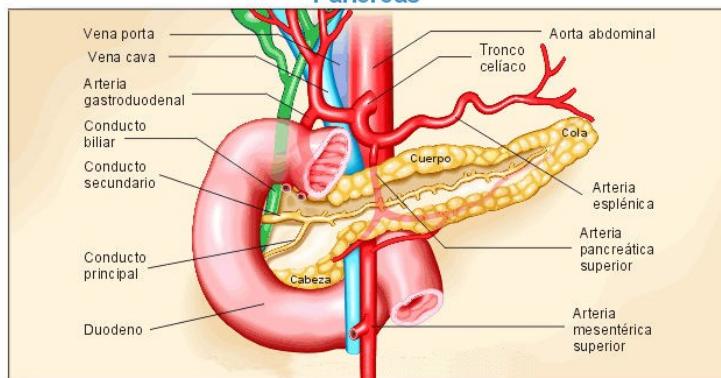

EL OÍDO



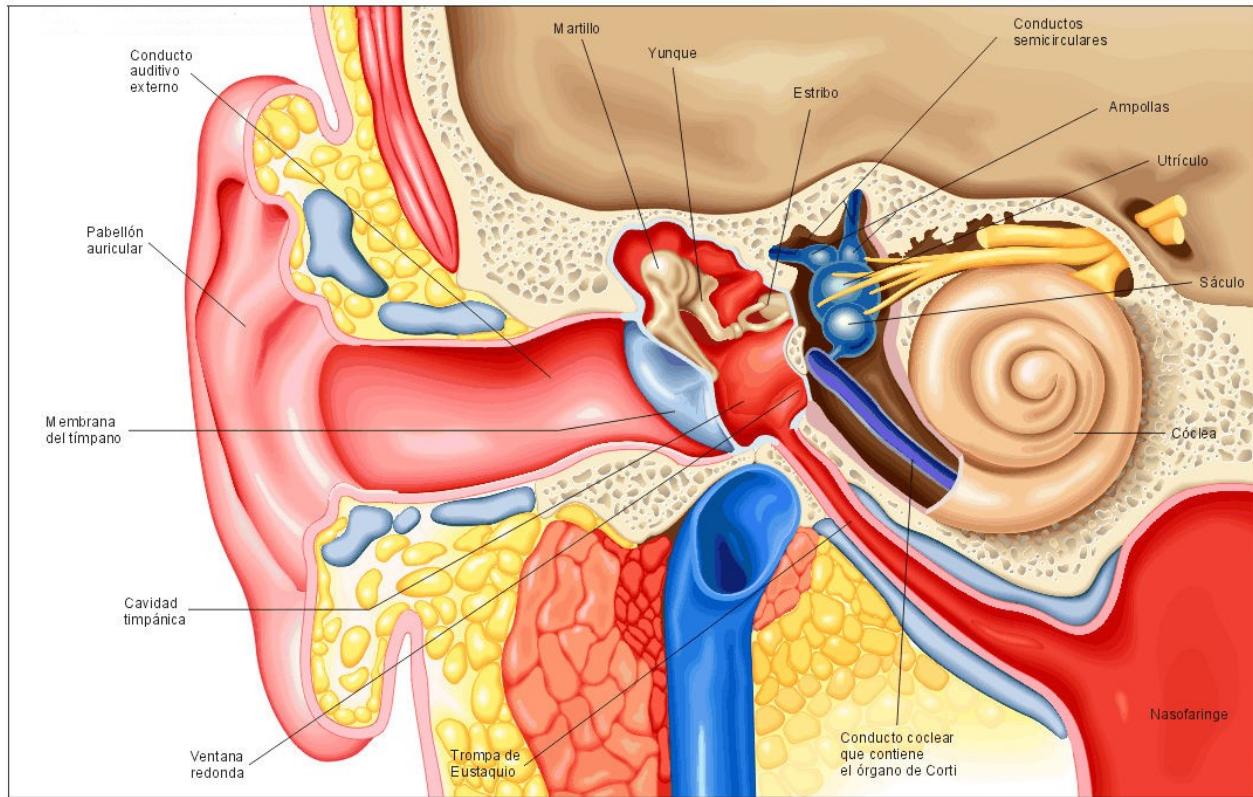

Oído interno



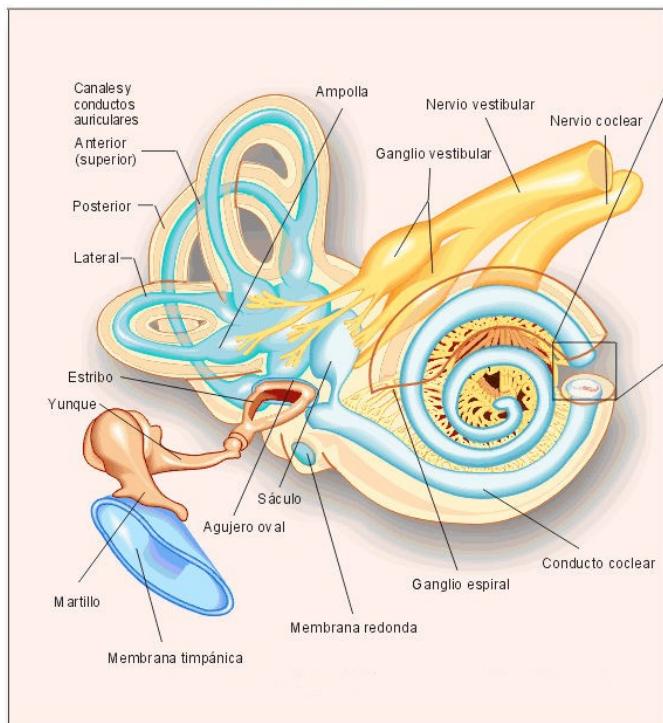

Corte a través de una espira de la cóclea

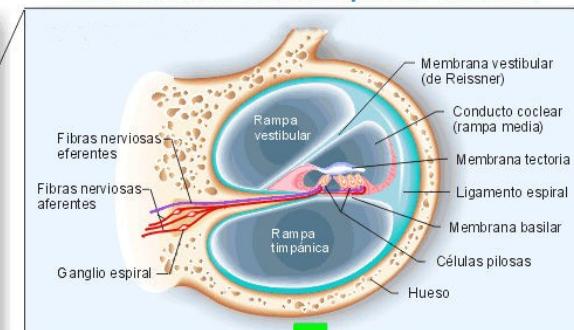

Órgano de Corti

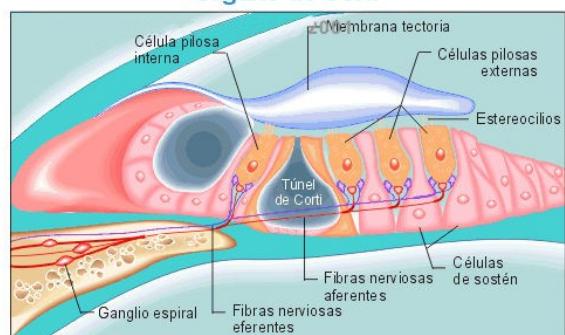

EL SISTEMA URINARIO

Diagrama del sistema urinario



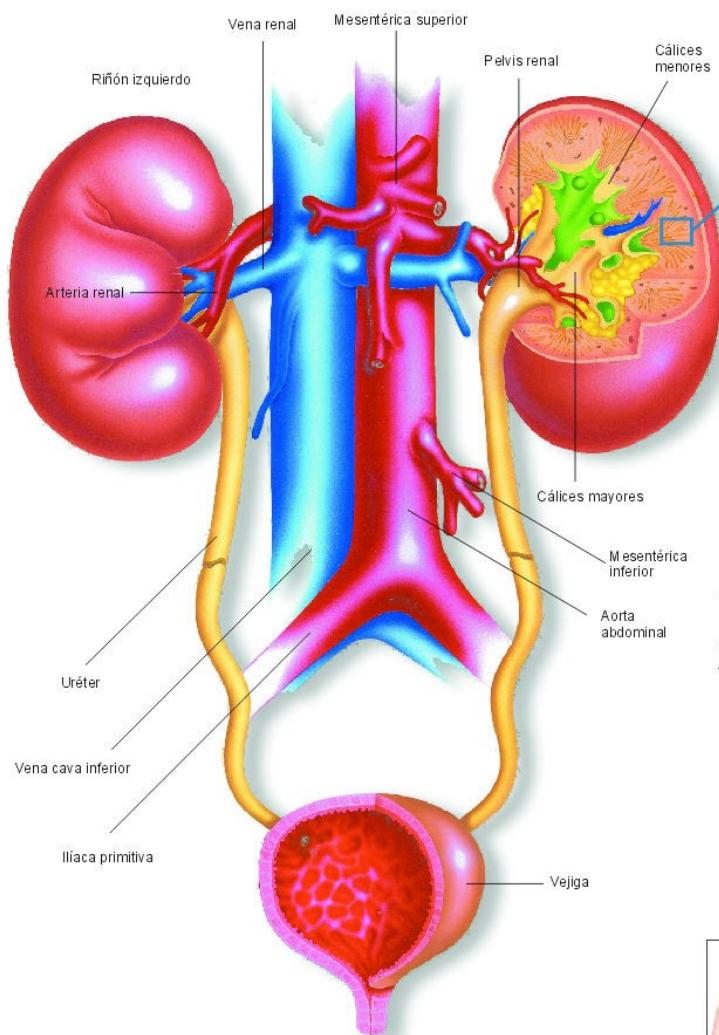

El nefrón



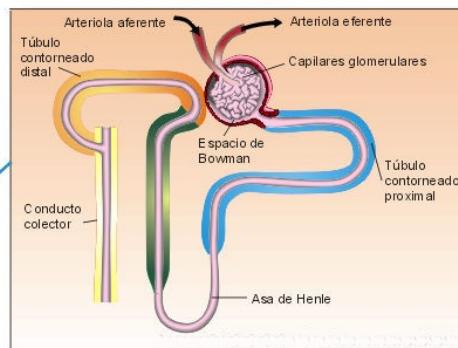

El glomérulo renal



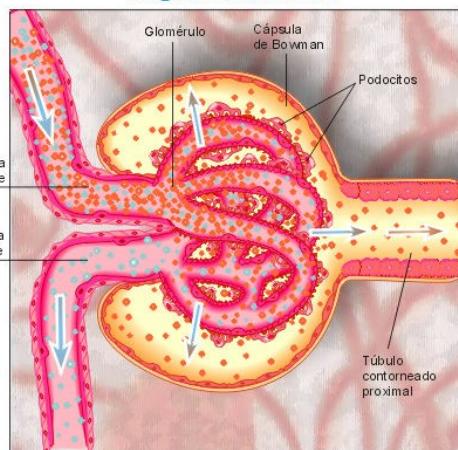

Las uretras femenina y masculina

